Tropical Journal of Pharmaceutical Research February 2024; 23 (2): 473-480 ISSN: 1596-5996 (print); 1596-9827 (electronic) © Pharmacotherapy Group, Faculty of Pharmacy, University of Benin, Benin City, 300001 Nigeria.

> Available online at http://www.tjpr.org http://dx.doi.org/10.4314/tjpr.v23i2.30

Original Research Article

Efficacy of sodium creatine phosphate in pediatric viral myocarditis and cellular immune functions

Xinhong Liu¹, Junhua Li², Rui Li³, Hongbo Zhang³, Keya Chen^{2*}

¹Department of Pediatrics, Dezhou Traditional Chinese Medicine Hospital, Dezhou, ²Department of Pediatrics, The Second People's Hospital of Dongying, Dongying, ³Department of Pediatrics, Lingcheng District Hospital of Traditional Chinese Medicine, Dezhou, Shandong, China

*For correspondence: Email: wonderful_cky@163.com; Tel: +86-018766731425

Sent for review: 18 September 2023

Revised accepted: 6 February 2024

Abstract

Purpose: To investigate the effectiveness of sodium creatine phosphate (SCP) in pediatric viral myocarditis, and cellular immune functions.

Methods: Clinical data of 83 children with viral myocarditis admitted to Dezhou Traditional Chinese Medicine Hospital, China between May 2019 and June 2021 were collected and randomly assigned to control (n = 41) and study groups (n = 42). Control group (CNG) received conventional treatment for 14 days, including intravenous drip of sodium fructose diphosphate, vitamin C, and ribavirin, with the addition of prednisone if necessary. Study group (SG) received SCP in addition to conventional treatment for 14 days. Clinical efficacy, cardiac function, inflammatory and immune markers, myocardial injury, and adverse effects at the end of treatment were determined.

Results: Results indicated a significantly higher total effective rate in study group (95.24 %) compared to control group (78.05 %) (p < 0.05). Study group demonstrated significantly lower heart rates and improved cardiac output, stroke volume, and left ventricular ejection fraction after 14 days of treatment compared to control group (p < 0.05). Furthermore, study group exhibited significant reduction in levels of inflammatory markers (p < 0.05), enhanced cellular immune markers (p < 0.05), and reduced myocardial injury and remodeling markers (p < 0.05). Both groups showed similar incidence of adverse reactions.

Conclusion: Sodium creatine phosphate (SCP) is effective in treating pediatric viral myocarditis, enhances cardiac function, restores cellular immune function, reduces inflammation, and minimizes myocardial damage and remodeling. There will be need to evaluate the long-term efficacy and prognosis of SCP in treating pediatric viral myocarditis in the future.

Keywords: Viral myocarditis, Sodium creatine phosphate, Cardiac function, Cellular immune function, Myocardial remodeling

This is an Open Access article that uses a funding model which does not charge readers or their institutions for access and distributed under the terms of the Creative Commons Attribution License (http://creativecommons.org/licenses/by/4.0) and the Budapest Open Access Initiative (http://www.budapestopenaccessinitiative.org/read), which permit unrestricted use, distribution, and reproduction in any medium, provided the original work is properly credited.

Tropical Journal of Pharmaceutical Research is indexed by Science Citation Index (SciSearch), Scopus, Web of Science, Chemical Abstracts, Embase, Index Copernicus, EBSCO, African Index Medicus, JournalSeek, Journal Citation Reports/Science Edition, Directory of Open Access Journals (DOAJ), African Journal Online, Bioline International, Open-J-Gate and Pharmacy Abstracts

INTRODUCTION

Viral myocarditis is a prevalent cardiomyopathy in clinical pediatrics characterized by myocardial cell degeneration or necrosis. It is caused by viral invasion of the heart, leading to diffusion or focal inflammatory lesions of the myocardium [1]. Clinical manifestations of the disease include palpitations, weakness, chest pain, shortness of breath, and other symptoms. Timely treatment and adequate rest during onset of the disease are crucial in preventing the persistence of the disease and subsequent effects on the child's growth and development, including cardiogenic shock and acute myocardial failure [2]. Clinical treatment of pediatric viral myocarditis currently involves antiviral agents, infection inhibition, and myocardial nutrition, but overall efficacy remains sub-optimal, and poor prognosis may result in unsatisfactory cardiac function recovery [3]. Therefore. current effective treatment for pediatric viral mvocarditis gathered has worldwide attention.

Sodium creatine phosphate (SCP) is a highenergy phosphate compound used mainly to protect the myocardium during cardiac surgery and to improve metabolic abnormalities of the myocardium in hypoxic conditions [4]. Given the pathological characteristics of pediatric viral myocarditis, including myocardial cell degeneration or necrosis, SCP is hypothesized to be an effective treatment option for the disease. Sodium creatine phosphate (SCP) is applied effectively in the clinical treatment of cardiovascular diseases multiple including chronic heart failure and myocardial infarction [5]. Ma et al [6] have found that SCP exhibits a significant therapeutic effect in the treatment of pediatric viral myocarditis by effectively reducing myocardial enzymes and troponin levels and improving the prognosis of the disease. Therefore, this current research was aimed at investigating the efficacy of SCP in pediatric viral myocarditis, and its effects on cardiac and cellular immune function.

METHODS

General data

In this retrospective study, clinical data of 83 children admitted to Dezhou Traditional Chinese Medicine Hospital between May 2019 and June 2021 were enrolled and assigned to control and study groups comprising 41 and 42 patients respectively. The research followed the Helsinki Declaration [7] and approval was granted by the Ethics Committee of Dezhou Traditional Chinese Medicine Hospital (approval no. DZSZYY20221206). Guardians of all the patients signed and submitted written informed consents.

Inclusion criteria

Patients who met the diagnostic criteria of viral myocarditis [8], were between 2 - 12 years of age and had perfect clinical data.

Exclusion criteria

Patients allergic to therapeutic drugs such as sodium phosphocreatine, use of glucocorticoids and other drugs within 1 month before enrollment, combined congenital heart disease, pericardial effusion, and myocardial infarction, as well as combined serious liver, kidney, and other important organ dysfunction and malignant tumors.

Treatment

All children included in this study (control and study groups) received conventional treatment for 14 days, which comprised an intravenous drip of 100 mg/kg/day sodium fructose diphosphate (Heilongjiang Jiang Shi Pharmaceutical Co., Ltd., (approval no. H20044931) Harbin, China), an intravenous drip of 150 mg/kg/day vitamin C (Xi'an Yuanda Detian Pharmaceutical Co., Ltd., (approval no. H61023607) Xi'an, China), and an intravenous drip of 15 mg/kg/day ribavirin (Hubei Weishi Biological Pharmaceutical Co., Ltd., (approval no. H19993165) Huangshi, China), with the addition of Prednisone (Xinjiang Yindoland Pharmaceutical Co., Ltd., approval no. H65020151, Urumqi, China) if necessary. Study group received additional intervention with SCP (Shandong Luoxin Pharmaceutical Group Co., Ltd., (approval no. H20183477) Linyi, China), which was administered intravenously at a dosage of 1 g dissolved in 250 mL of 9 % sodium chloride solution (adjusted to 0.5 g for children aged \leq 10 years) Treatment period for both groups was 14 days.

Evaluation of parameters/indices

Clinical efficacy

Clinical efficacy was assessed after treatment and classified as markedly effective (symptoms and signs disappeared or significantly reduced, mvocardial spectrum significantly enzyme improved or returned to normal, and ST segment and T-wave (ST-T) changes or electrocardiogram (ECG) arrhythmias disappeared or reduced by over 90 %); effective (symptoms and signs reduced, myocardial enzyme spectrum restored, and abnormal changes in ECG reduced by 50 - 90 %); ineffective (symptoms and signs reduced or progressed, myocardial enzyme spectrum did not improve or deteriorate, and abnormal changes in ECG reduced by less than 50 %). The overall efficacy rate was calculated by summing the markedly effective rate and effective rate [9].

Cardiac function

Trop J Pharm Res, February 2024; 23(2): 474

Cardiac ultrasound was used to assess heart rate (HR), cardiac output (CO), stroke volume (SV), and left ventricular ejection fraction (LVEF) before and after 14 days of treatment in both groups [10].

Inflammatory response

Fasting venous blood (10 mL) was extracted from both groups before and after 14 days of treatment. The collected blood sample was centrifuged at 35 rev/min for 10 min, and the harvested serum was used to measure inflammatory marker levels including tumor necrosis factor (TNF)- α , interleukin (IL)-6, IL-8, and IL-17 using enzyme-linked immunosorbent assay (ELISA) technique [11].

Cellular immune function

Flow cytometry was used to detect T-lymphocyte subsets (CD3+, CD4+, CD8+) before and after 14 days of treatment in both groups [12].

Myocardial injury

Brain natriuretic peptide (BNP), creatine kinase isoenzyme (CK-MB), lactate dehydrogenase (LDH), and cardiac troponin T (cTnT) levels were measured before treatment and after 14 days of treatment using an automatic biochemical analyzer [13].

Myocardial remodeling

The transforming growth factor (TGF)-β1, matrix metalloproteinase (MMP)-9, type I collagen pyridine cross-linked terminal peptide (ICTP), and type I procollagen amino-terminal peptide (PINP) levels were measured using enzyme-linked immunosorbent assay kit (Shanghai Chembond Biotechnology Co., Shanghai, China).

Adverse effect

Frequency of nausea and vomiting, skin pruritus, and fatigue were recorded for both groups.

Statistical analysis

Statistical data were analyzed using Statistic Package for Social Science (SPSS) 23.0 software (IBM, Armonk, NY, USA). The Shapiro-Wilk test was used to assess the normality of the data distribution. Continuous variables with normal distribution, including cardiac function, inflammatory response, cellular immune function, myocardial injury, and myocardial remodeling index, were presented as mean ± standard deviation (SD) and analyzed using student t-test. Categorical variables were presented as n (%) and analyzed using Chi-square (χ^2) test. *P* < 0.05 was considered statistically significant.

RESULTS

Baseline information

There were 51 males and 32 females. Mean age was 6.25 ± 1.57 years, and duration of the disease was between 1 – 4 months, with a mean duration of 2.74 ± 1.16 months. There was no significant difference in baseline data of both groups (p > 0.05) (Table 1).

Clinical efficacy

Overall effectiveness rate of study and control group was 95.24 % and 78.05 % respectively. Study group exhibited significantly higher (p < 0.05) overall effectiveness rate compared to control group (Table 2).

 Table 1: Comparison of baseline information between the two groups (mean ± SD)
 Image: SD

Group	Sex (M/F)	Age (years)	Duration of disease (months)	Body weight (kg)	Type of causative agent (C/CV/EB/RO)
Control $(n = 41)$	24/17	6.08±1.65	2.65±1.38	30.54±2.84	31/5/3/2
Study (n = 42)	27/15	6.34±1.56	2.88±1.42	30.19±3.15	30/5/4/3

Note: C (Coxsackievirus), CV (Cytomegalovirus), EB (EB virus), RO (rotavirus)

 Table 2: Comparison of clinical efficacy between two groups n (%)

Group	Markedly effective	Effective	Ineffective	Total effective
Control (n = 41)	18(43.90)	14(34.15)	9(21.95)	32(78.05)
Study (n = 42)	24(57.14)	16(38.10)	2(4.76)	40(95.24)
X ²				5.332
P-value				0.021

Parameter/Group	Before treatment	After treatment	Parameters/Group	Before treatment	After treatment
Heart rate (beats/min)			TNF-α (ng/mL)		
Control	92.01±3.45	86.47±3.04*	Control	9.56±1.58	6.25±1.32 [*]
Study	91.71±3.29	80.38±2.24*#	SG	9.89±1.67	3.84±1.18 ^{*#}
Cardiac output (mL)			IL-6 (ng/mL)		
Control	63.33±3.45	69.69±4.02*	Control	63.33±3.45	69.69±4.02 [*]
Study	63.78±3.63	78.02±4.38*#	Study	63.78±3.63	78.02±4.38 ^{*#}
Stroke volume (L/min)			IL-8 (ng/mL)		
Control	3.69 ± 0.62	5.25±0.67*	Control	61.58±5.62	35.21±3.67*
Study	3.85 ± 0.65	6.75±0.81* [#]	Study	62.15±5.25	24.75±2.81 ^{*#}
Left ventricular ejectio	n fraction LVE	F (%)	IL-17 (pg/mL)		
Control	42.36±2.22	52.98±3.17*	Control	518.65±85.69	348.5±38.15 [*]
Study	42.71±2.19	60.29±4.25*#	Study	516.87±88.42	230.58±32.58 ^{*#}
Values are presented as mean \pm SD. * <i>P</i> < 0.05 vs. same group before treatment, * <i>p</i> < 0.05 vs. control group after 14 days treatment		Values are presented as mean \pm SD. * <i>P</i> < 0.05 vs. the same group before treatment, # <i>p</i> < 0.05 vs. control group after 14 days of treatment			

Table 3: Comparison of cardiac function between thetwo groups (mean \pm SD)

Table 4: Comparison of inflammatory responsesbetween the two groups (mean ± SD)

Table 5: Comparison of cellular immune function between the two groups (mean ± SD)

Group	CD3+ (%)		CD4+ (%)		CD8+ (%)	
	Before	After	Before	After	Before	After
	treatment	treatment	treatment	treatment	treatment	treatment
Control (n=41)	44.19±2.49	50.68±3.53*	32.42±2.16	36.66±2.21*	23.08±1.87	25.41±1.67*
Study (n=42)	44.56±2.72	58.71±4.06* [#]	32.73±2.24	41.28±2.32*#	23.21±1.96	28.95±1.91*#

*P < 0.05 vs. same group before treatment, p < 0.05 vs. control group after 14 days treatment

Cardiac function

There was no significant difference in cardiac function before treatment in study and control groups (p > 0.05). After 14 days of treatment, both groups showed significantly reduced heart rate (HR) and a significant increase in CO (cardiac output), SV (stroke volume), and LVEF (left ventricular ejection fraction) compared with before treatment (p < 0.05). Also, study group exhibited significantly lower HR and higher CO, SV, and LVEF compared to control group (p < 0.05) (Table 3).

Inflammatory response

There was no significant difference in levels of inflammatory response before treatment in both groups (p > 0.05). However, serum levels of TNF- α , IL-6, IL-8, and IL-17 were significantly reduced in both groups after 14 days of treatment with study group showing lower levels compared to control group (p < 0.05) (Table 4).

Cellular immune function

Both groups ' pre-treatment indices of cellular immune function did not show any significant differences (p > 0.05). However, CD3+, CD4+, and CD8+ levels significantly increased in both groups after 14 days of treatment, and higher levels were observed in study group (p < 0.05) (Table 5).

Myocardial injury

There was no statistical difference in indices of myocardial injury (BNP, K-MB, LDH and cTnT) before treatment compared in both groups (p > 0.05). However, BNP, CK-MB, LDH, and cTnT levels were significantly reduced in both groups after 14 days of treatment, and lower levels were observed in study group (p < 0.05) (Figures 1 A to D).

Myocardial remodeling

There was no significant difference in TGF- β 1, MMP-9, ICTP, and PINP levels before treatment in both groups (p > 0.05). However, after 14 days of treatment, TGF- β 1, MMP-9, ICTP, and PINP levels were significantly reduced in both groups and study group showed even significantly lower levels (p < 0.05) (Figures 2 A to D).

Adverse reactions

Both groups demonstrated no significant difference in the incidence of adverse reactions (p > 0.05) (Table 6).

DISCUSSION

Pediatric viral myocarditis does have some clinical symptoms in the early stage, including

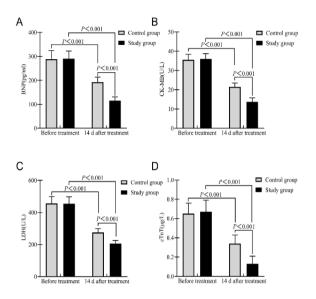

Figure 1: Effect of sodium creatine phosphate on myocardial injury in pediatric patients with viral myocarditis. (A, B, C and D) show that the levels of BNP, K-MB, LDH and cTnT respectively were significantly lower in children treated with sodium creatine phosphate for 14 days, and were significantly lower in study group compared to control group (p < 0.001)

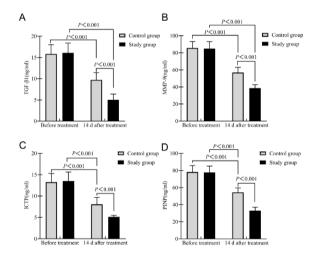

Figure 2: Effect of sodium creatine phosphate on myocardial remodeling indices in pediatric patients with viral myocarditis. (A, B, C and D) show that the levels of TGF- β 1, MMP-9, ICTP and PINP respectively were significantly lower in children treated with sodium creatine phosphate for 14 days, and were significantly lower in study group compared to control group (p < 0.001)

vomiting, fever, cough and diarrhea, which is easilv ignored. However, as the disease progresses, typical and more serious symptoms such as chest tightness, panic, poor mental health, and in severe cases, respiratory distress, pallor and even sudden death may occur [14]. At present, there are no specific clinical drugs for pediatric viral myocarditis, and treatments such as myocardial nutrition and antivirals are usually used to reduce myocardial damage and relieve symptoms, but the efficacy is not substantial [15]. In this study, sodium creatine phosphate (SCP) was used to treat pediatric viral myocarditis, and the findings revealed a higher overall effective rate in study group (95.24 %) compared to control group (78.05 %). Also, heart rate significantly reduced in both groups after treatment for 14 days, and was significantly lower, while CO, SV, and LVEF were significantly higher in study group.

It is therefore suggested that SCP is an effective treatment approach for pediatric viral myocarditis since it effectively improves cardiac function in children. The reason for this analysis is that the main active ingredient of SCP is phosphocreatine, which plays a pivotal part in muscle energy metabolism and is a reserve of chemical energy for cardiac and skeletal muscle [16].

Sodium creatine phosphate (SCP) promotes recovery of myocardial function by converting adenosine diphosphate adenosine to triphosphate (ATP) in the body and maintaining the stability of cell membranes [17]. Also, SCP effectively inhibits lysyl lipase and reduces oxygen-free radical damage, which in turn improves abnormal myocardial metabolism and promotes recovery of myocardial function. In the past few years, with the deepening of viral myocarditis research, pathological changes have been reported to be related to its impairment of cellular immune function. Conversely, viral infection of cardiomyocytes results in a large number of T lymphocytes infiltrating the myocardium, leading to focal necrosis and myocardial fibrosis [18]. Li et al [19] found that children with viral myocarditis exhibited significantly lower immune function than the normal population.

Table 6: Comparison of adverse reactions between the two groups n (%)

Group	Nausea and vomiting	ltchy skin	Weakness	Total
Control (n=41)	1(2.44)	1(2.44)	1(2.44)	3(7.32)
Study (n=42)	1(2.38)	1(2.38)	2(4.76)	4(9.52)
X ²				0.001
<i>P</i> -value				0.974

Viral infection of cardiomyocytes triggers an inflammatory response in addition to direct viral damage, which aggravates myocardial damage and further reduces cardiac function [20]. Kraft et al [21] found that serum levels of TNF-a, IL-6, IL-8, and IL-17 were significantly higher in children with viral myocarditis compared to healthy population. The findings of the current research revealed that both groups had lower serum TNFα, IL-6, IL-8, and IL-17 levels after 14 days of treatment, which were significantly lower in study group. Furthermore, CD3+, CD4+, and CD8+ though significantly higher in both groups were still far higher in study group. It therefore indicated that SCP effectively promotes recovery of cellular immune function in children with viral myocarditis, inhibits inflammatory response, reduces myocardial injury, and promotes physical recovery. Myocardial injury is the main pathological feature of pediatric viral myocarditis, and BNP is mainly secreted after ventricular myocyte damage, which effectively reflects the cardiac function of children [22].

Both CK-MB and LDH are involved in the regulation energy of myocardial tissue metabolism and have high specificity for myocardial injury. When myocardial cells are damaged, CK-MB and LDH concentrations increase significantly. The cTnT serves as a sensitive and specific biomarker for myocardial damage, and it has a high predictive value in the prognosis of children with viral myocarditis [23]. As the disease progresses in children with viral myocarditis, there is a phenomenon of myocardial remodeling during the repair process of damaged myocardial cells, which further reduces cardiac function [24]. During myocardial collagen abnormalities in remodeling, metabolism occur, leading to an elevation in levels of type I collagen catabolic product (ICTP), and the anabolic product (PINP). Also, MMP-9 plays a vital role in the regulation of type I collagen metabolism, while TGF-B1 accelerates the breakdown of collagen metabolism [25].

The finding of this research revealed that after treatment for 14 days, there was a significant decrease in BNP, CK-MB, LDH, cTnT, TGF-B1, MMP-9, ICTP, and PINP levels in both groups, and study group showed a more significant reduction (p < 0.05). These findings suggest that SCP effectively inhibits myocardial remodeling, reduces mvocardial iniurv. and promotes recovery of cardiac function in children with viral Furthermore, myocarditis. there was no significant difference in the incidence of adverse effects (p > 0.05), indicating that SCP has a good safety profile and this may contribute to compliance of children taking the drug. This

research has therefore contributed valuable insights into the management of viral myocarditis in pediatric patients.

Limitations of this study

The current research has several limitations, including a small sample size, and simple source, and it is only a single-center study, which may lead to some bias in the results. Also, the long-term efficacy and prognosis of SCP in treating pediatric viral myocarditis have not been evaluated and analyzed thus creating the need for further research.

CONCLUSION

Sodium creatine phosphate (SCP) is an effective treatment approach for pediatric viral myocarditis which effectively enhances cardiac function as well as alleviates myocardial injury in children. It promotes the recovery of cellular immune function, reduces inflammatory response, and inhibits myocardial remodeling with a low incidence of adverse effect. There will be the need to evaluate the long-term efficacy and prognosis of SCP in treating pediatric viral myocarditis in the future.

DECLARATIONS

Acknowledgements

None provided.

Funding

None provided.

Ethical approval

None provided.

Availability of data and materials

The datasets used and/or analyzed during the current study are available from the corresponding author on reasonable request.

Conflict of Interest

No conflict of interest associated with this work.

Contribution of Authors

We declare that this work was done by the authors named in this article and all liabilities pertaining to claims relating to the content of this article will be borne by the authors. Xinhong Liu and Junhua Li contributed equally to this work.

Open Access

This is an Open Access article that uses a funding model which does not charge readers or their institutions for access and distributed under the terms of the Creative Commons Attribution License (http://creativecommons.org/licenses/by/ 4.0) and the Budapest Open Access Initiative (http://www.budapestopenaccessinitiative.org/rea d), which permit unrestricted use, distribution, and reproduction in any medium, provided the original work is properly credited.

REFERENCES

- Shi H, Yu Y, Liu X, Yu Y, Li M, Wang Y, Zou Y, Chen R, Ge J. Inhibition of calpain reduces cell apoptosis by suppressing mitochondrial fission in acute viral myocarditis. Cell Biol Toxicol 2022; 38(3): 487-504.
- Cao Y, Huang D, Lin R, Zong R, Huang C, Wang Y, Liu J. Anti-inflammatory effects of bitongling granules are mediated through the suppression of miR-21/p38 MAPK/TLR4/NF-κB signaling in H9C2 rat cardiac cells exposed to lipopolysaccharides. Trop J Pharm Res 2022; 21(3): 507-514 doi: 10.4314/tjpr.v21i3.8
- Li Q, Liu S, Ma X, Yu J. Clinical efficacy of creatine phosphate sodium and/or vitamin C in the treatment of children with viral myocarditis: a meta-analysis. Comput Math Method M 2022; 2022: 3840891.
- Ji J, Wang Y, Zhao H. Clinical study on Tongxinluo capsules combined with creatine phosphate sodium in treatment of chronic heart failure. Drugs Clin 2019; 34(7): 1988-1992.
- Wang XW, Wei B. Effect of creatine phosphate sodium in the treatment of ventricular arrhythmia after acute myocardial infarction. Hainan Med J 2015; (8): 1126-1128.
- Ma K, Kou Y, Lu R, Li YX, Yang Q. Efficacy of sodium creatine phosphate in treatment of viral myocarditis in children and its effect on myocardial enzyme and troponin levels. Heibei Med 2020; 26(2): 190-193.
- World Medical Association. World Medical Association Declaration of Helsinki: ethical principles for medical research involving human subjects. JAMA 2013; 310(20): 2191-2194.
- Subspecialty Group of Cardiology, the Society of Pediatrics, Chinese Medical Association; Collaborating Group of Myocarditis, the Subspecialty Group of Cardiology, the Society of Pediatrics, Chinese Medical Association; Editorial Board, Chinese Journal of Pediatrics; Pediatric Cardiology Committee, Chinese College of Cardiovascular Physicians, Chinese Medical Doctor Association. Diagnostic recommendation for myocarditis in children (version 2018). Zhonghua Er Ke Za Zhi 2019; 57(2): 87-89. Chinese.

- Ye RG. Internal Medicine. Sixth Edition. Beijing: People's Medical Publishing House; 2004, pp. 341-343.
- Zheng C, Wu SM, Lian H, Lin YZ, Zhuang R, Thapa S, Chen QZ, Chen YF, Lin JF. Low-intensity pulsed ultrasound attenuates cardiac inflammation of CVB3induced viral myocarditis via regulation of caveolin-1 and MAPK pathways. J Cell Mol Med 2019; 23(3): 1963-1975.
- Lv XW, Wang RH. Impact of metoprolol on peripheral blood Th17 cells and related factors levels in patients with chronic heart failure. Pract J Cardiac Cerebral Pneumal Vasc Dis 2015; (6): 7-12.
- Ba HJ, Xu LL, Li XD, Lin YS, Peng HM, Wang HS, Qin YZ. Chronic active epstein-barr virus infection combined with systemic vasculitis: A case report and literature review. Pract Clin Med 2019; 20(4): 66-68, 73.
- Balla S, Vasudevan A, Littrell R, Aggarwal K. Myocardial injury after blunt trauma: cardiac magnetic resonance imaging and intravascular ultrasound to the rescue. Circulation 2015; 132(9): 849-851.
- 14. Basavalingappa RH, Arumugam R, Lasrado N, Yalaka B, Massilamany C, Gangaplara A, Riethoven JJ, Xiang SH, Steffen D, Reddy J. Viral myocarditis involves the generation of autoreactive T cells with multiple antigen specificities that localize in lymphoid and non-lymphoid organs in the mouse model of CVB3 infection. Mol Immunol 2020; 124: 218-228.
- 15. Wang W, Yu WY, Lv J, Chen LH, Li Z. Effect of creatine phosphate sodium on bispectral index and recovery quality during the general anesthesia emergence period in elderly patients: A randomized, double-blind, placebocontrolled trial. J Int Med Res 2018; 46(3): 1063-1072.
- 16. Wang X, Xu Y, Yu X, Dey A, Zhang HY, Zink CM, Wodka D, Porter G, Matter WF, Porras L, et al. Effects of pharmacological inhibition of the sodium-dependent phosphate cotransporter 2b (NPT2b) on intestinal phosphate absorption in mouse and rat models. Pharmacol Res Perspe 2022; 10(2): e938.
- 17. Zhang J, Wang CH, Liu XJ, Cheng SF, Han LH, Lv CL. Efficacy and safety analysis of dopamine combined with creatine phosphate sodium in the treatment of infantile pneumonia combined with heart failure. J Biol Reg Homeos Ag 2020; 34(6): 2103-2108.
- Yue-Chun L, Gu XH, Li-Sha G, Zhou DP, Xing C, Guo XL, Pan LL, Song SY, Yu LL, Chen GY, et al. The vagus nerve plays a pivotal role in CD4+ T cell differentiation during CVB3-induced murine acute myocarditis. Virulence 2021; 12(1): 360-376.
- Li L, Li L, Xiao L, Shangguan J. Progranulin ameliorates coxsackievirus-B3-induced viral myocarditis by downregulating Th1 and Th17 cells. Exp Cell Res 2018; 367(2): 241-250.
- 20. Goetzke CC, Althof N, Neumaier HL, Heuser A, Kaya Z, Kespohl M, Klingel K, Beling A. Mitigated viral myocarditis in A/J mice by the immunoproteasome inhibitor ONX 0914 depends on inhibition of systemic inflammatory responses in CoxsackievirusB3 infection. Basic Res Cardiol 2021; 116(1): 7.

Trop J Pharm Res, February 2024; 23(2): 479

- 21. Kraft L, Erdenesukh T, Sauter M, Tschope C, Klingel K. Blocking the IL-1beta signaling pathway prevents chronic viral myocarditis and cardiac remodeling. Basic Res Cardiol 2019; 114(2): 11.
- 22. Xia K, Zhang Y, Sun D. miR-217 and miR-543 downregulation mitigates inflammatory response and myocardial injury in children with viral myocarditis by regulating the SIRT1/AMPK/NF-kappaB signaling pathway. Int J Mol Med 2020; 45(2): 634-646.
- 23. Wu L, Woudstra L, Dam TA, Germans T, van Rossum AC, Niessen H, Krijnen P. Electrocardiographic changes

are strongly correlated with the extent of cardiac inflammation in mice with Coxsackievirus B3-induced viral myocarditis. Cardiovasc Pathol 2021; 54: 107367.

- Qin L, Liu H, Wang J, Wang W, Zhang L. Crocetin exerts a cardio-protective effect on mice with coxsackievirus B3-induced acute viral myocarditis. J Oleo Sci 2021; 70(8): 1115-1124.
- 25. Li J, Tu J, Gao H, Tang L. MicroRNA-425-3p inhibits myocardial inflammation and cardiomyocyte apoptosis in mice with viral myocarditis through targeting TGFbeta1. Immun Inflamm Dis 2021; 9(1): 288-298.